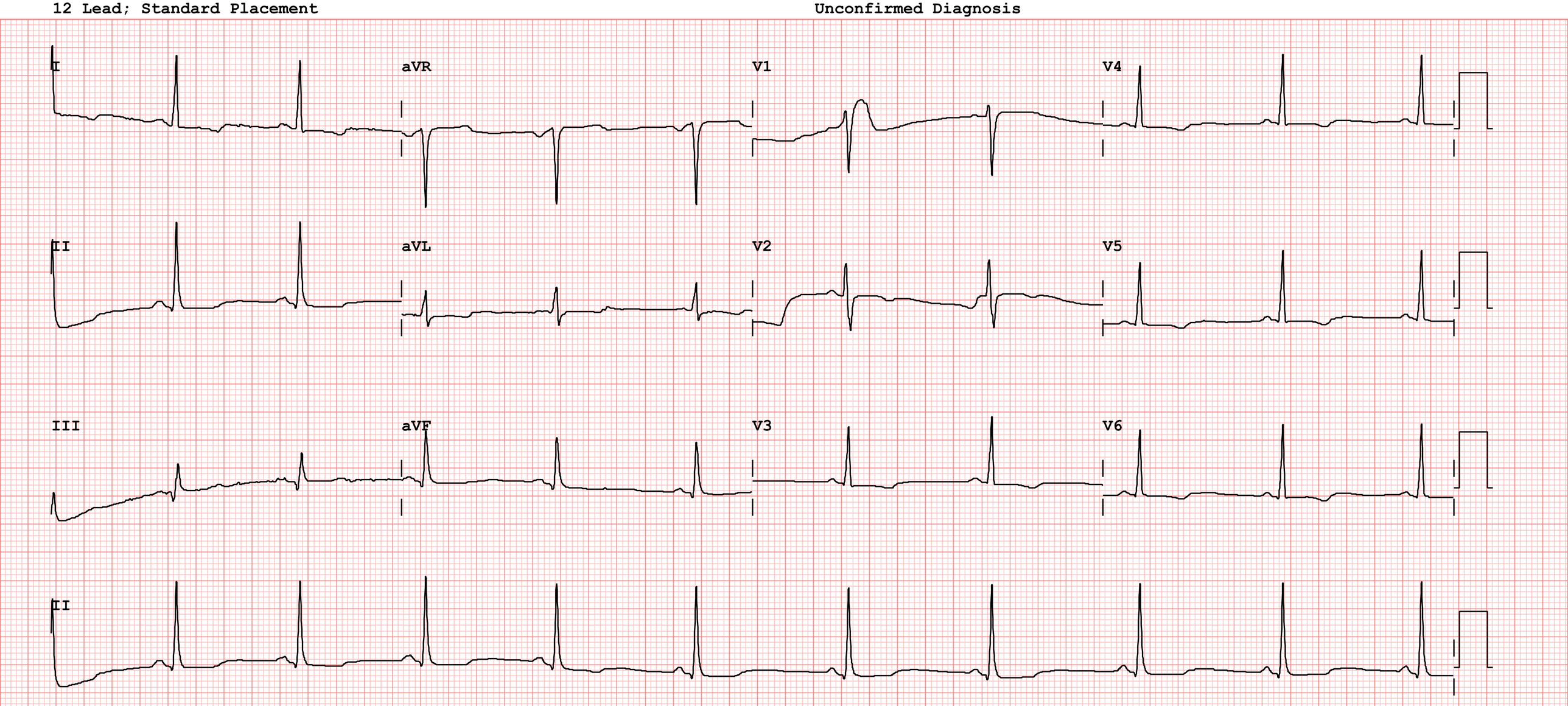
KOTHAKONDA SRAVANTHI 24/10/2024 14:13:43

29 Years Female SRINIVASA HEART CENTRE,HNK,WGL.

Rate	61	. SINUS RHYTHM	normal P axis, V-rate 50- 99
RR	984	. CONSIDER LEFT ATRIAL ENLARGEMENT	wide or notched P waves
PR	128	. BORDERLINE REPOLARIZATION ABNORMALITY	ST dep & abnormal T
QRSD	95	. BASELINE WANDER IN LEAD(S) V3,V4,V5,V6	
QT	423		
QTcB	426		
QTcF	425		
--AXIS--			
P	46		
QRS	45		
T	199		

- BORDERLINE ECG -

12 Lead; Standard Placement Unconfirmed Diagnosis



Device: Speed: 25 mm/sec Limb: 10 mm/mV Chest: 10.0 mm/mV F 60~ 0.15-150 Hz 100B CL P?